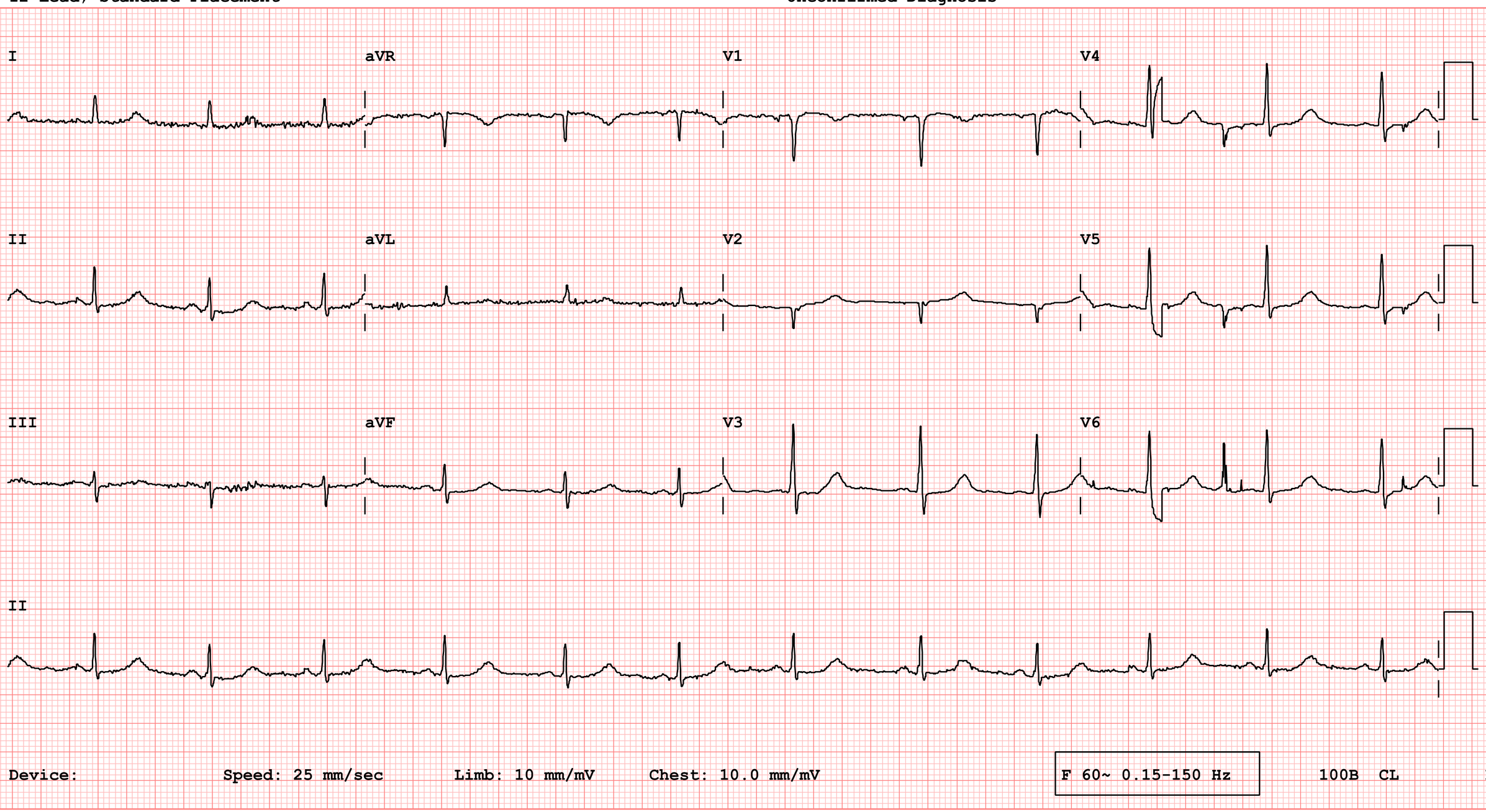
KALLEPELLY LATCHAMMA 08/08/2022 13:11:24

75 Years Female SRINIVASA HEART CENTRE,HNK,WGL.

Rate	73	. SINUS RHYTHM	normal P axis, V-rate 50- 99
RR	822	. PROBABLE ANTEROSEPTAL INFARCT, OLD	Q >30mS & abn ST-T, V1-V2
PR	145		
QRSD	91		
QT	412		
QTcB	454		
QTcF	440		
--AXIS--			
P	67		
QRS	24		
T	42		

- ABNORMAL ECG -

12 Lead; Standard Placement Unconfirmed Diagnosis



Device: Speed: 25 mm/sec Limb: 10 mm/mV Chest: 10.0 mm/mV F 60~ 0.15-150 Hz 100B CL P?